Academíc Sciences

## International Journal of Pharmacy and Pharmaceutical Sciences

ISSN- 0975-1491

Vol 4, Suppl 3, 2012

**Research Article** 

## HEPATOPROTECTIVE EFFECT OF A WILD EDIBLE MUSHROOM ON CARBON TETRACHLORIDE-INDUCED HEPATOTOXICITY IN MICE

# KRISHNENDU ACHARYA<sup>1\*</sup>, SOUMYA CHATTERJEE<sup>1</sup>, GUNJAN BISWAS<sup>1</sup>, ANIRUDDHA CHATTERJEE<sup>2</sup>, GOUTAM KUMAR SAHA<sup>2</sup>

<sup>1</sup>Molecular and Applied Mycology and Plant Pathology Laboratory, Department of Botany, <sup>2</sup>Department of Zoology, University of Calcutta, 35, Ballygunge Circular Road, Kolkata- 700019, India. Email: krish\_paper@yahoo.com

## Received: 05 Jan 2012, Revised and Accepted: 31 Mar 2012

#### ABSTRACT

This study assessed hepatoprotection by ethanolic extract of a wild edible mushroom (*Macrocybe gigantea*) towards carbon tetrachloride (CCl<sub>4</sub>) intoxicated hepatic damage in mice. The extract was orally administered to the animals with hepatotoxicity induced by CCl<sub>4</sub> at a dose of 150 mg/kg once daily. Serum glutamate pyruvate tranaminase (SGPT), serum glutamate oxaloacetate transaminase (SGOT), alkaline phosphatase (ALP) and bilirubin content which was elevated due to CCl<sub>4</sub> intoxication was significantly reduced by the extract. Standard drug Silymarin was used as reference. In CCl<sub>4</sub> alone treated animals, lipid peroxidation was increased with decrease in superoxide dismutase (SOD), catalase (CAT), reduced glutathione (GSH) levels which represents the hepatic antioxidant status. The hepatic antioxidant status was restored with the extract treatment. Administration of the extract of *Macrocybe gigantea* indicated significant suppression of CCl<sub>4</sub> induced hepatotoxicity as confirmed by histopathological studies. Free radical scavenging and antioxidant activities may be the possible mechanism of hepatoprotection and may be conferred by the presence of high amount of phenolics compounds and flavonoids.

Keywords: Macrocybe gigantea, Carbon tetrachloride, Hepatoprotective activity, Antioxidant activity, Lipid peroxidation.

#### INTRODUCTION

The liver is an amazingly complex organ which virtually affects every physiological process of the body. Our body is protected from various injurious substances and toxic metabolic byproducts by the liver, which has been absorbed from intestinal tract<sup>1</sup> Xenobiotics are often reported to cause potential hepatic damage. Carbon tetrachloride (CCl<sub>4</sub>) is a xenobiotic introduced into the water mainly as industrial wastes from its primary use in manufacture of chlorofluorocarbons<sup>2</sup>, dry cleaning fluids, fire extinguishing agents, etc, producing hepatotoxicity in human beings and animals<sup>3</sup>. Centrilobular necrosis followed by hepatic fibrosis is the common characteristic of CCl<sub>4</sub> mediated hepatocyte injury<sup>4</sup>. The metabolism of CCl<sub>4</sub> in the liver leads to hepatic damage. CCl<sub>4</sub> binds to cytochrome  $P_{450}$  reductase. The enzyme substrate complex then loses a chloride ion and a free radical (CCl<sub>3</sub>) intermediate is generated which reacts with oxygen or takes a hydrogen from a donor to yield a secondary radical or reacts with lipids or proteins<sup>5</sup>. The lipid radicals thus formed add on molecular oxygen to generate lipid peroxyl radicals, which steals the hydrogen atoms from other lipid molecules and the process of lipid peroxidation propagates<sup>6</sup>. Trichloromethyl (CCl<sub>3</sub>) radical even reacts with reduced glutathione (GSH) and causes various pathological and toxicological manifestations7. CCl4 increases intercellular Ca2+ concentration and activates Kupffer cells, thereby releasing harmful cytokines that leads to the death of the hepatic tissue and oxidative stress8. Although modern medicine has made tremendous advancements, effective drugs that offer protection from liver damage, stimulate liver function or help to regenerate liver cells are still not available9. As an alternative approach, a number of medicinal preparations are recommended for the treatment of liver disease and offer significant relief<sup>10</sup>.

Asian countries have a long tradition of using mushrooms as medicine whereas in western hemisphere their use has increased since last decade<sup>11</sup>. Besides being a healthy food, mushrooms could be used as medicine for treatment of cancer, inflammation, heart ailments, diabetes, high blood pressure, hepatic damage, constipation, renal failure etc<sup>12-17</sup>. Antioxidants play a crucial role in hepatoprotective ability and hence the search for crude drugs of natural origin with this property has become a central focus of study of hepatoprotection today<sup>18</sup>. Mushrooms have been known to be potential source of antioxidants and capable of strong inhibition of lipid peroxidation<sup>12, 19-21</sup>.

*Macrocybe gigantea* of the Family Tricholomataceae, a wild edible mushroom is most conspicuous in the tropical region during rainy

season. They are robust in size and popular among the people of these areas because they are a gastronomic and nutritional delicacy. Our earlier investigation showed that ethanolic extract of *M. gigantea* possessed significant *in vitro* antioxidant activities<sup>22</sup>. Different antioxidants such as vitamin E, vitamin E- like compounds, 5-methylthioadenosine, colchicines, desferrioxamine was found to improve hepatic conditions significantly when treated in animals with CCl<sub>4</sub> induced damage<sup>23</sup>. Here, an attempt has been made to investigate hepaprotective activity of ethanolic extract of *Macrocybe gigantea* basidiocarp (MGEE) against CCl<sub>4</sub> induced liver damage in mice.

## MATERIALS AND METHODS

#### Sample collection and preparation

Basidiocarps of *M. gigantea* were collected from the forest and local market of Kolkata and adjoining area. Fresh mushrooms were randomly divided into three portions of 150 g each was dried at 40°C for 48 h in hot air oven. Dried mushroom powder was the extracted with 200 ml of ethanol at 30°C for 24 h at 150 rpm and filtered through Whatman No. 4 filter paper. The residue was then again extracted with another 200 ml of ethanol as described earlier. The total filtrate was then rotary evaporated to dryness at 40°C and redissolved in ethanol at a concentration of 10 mg/ml and stored at -20°C for further use<sup>13</sup>.

#### Phytochemical analysis

Total phenolic content in the MGEE were measured according to the method of Slinkard<sup>24</sup> using Folin-Ciocalteu reagent and pyrocatechol was kept as the standard. The total phenolic concentration was expressed as mg pyrocatechol equivalents (PE)/100 g dry weight. Flavonoid concentration of MGEE was also determined using quercetin as standard<sup>25</sup>. Total flavonoid concentration was expressed as mg quercetin equivalents (QE)/100 g dry weight.

#### Animals

Healthy Swiss albino mice (male) of approximately same age weighing about 20 g were used for the study. They were sheltered in polypropylene cages maintaining standard condition (12 h light/dark cycle;  $25 \pm 3^{\circ}$ C, RH 35-60%) and were fed with standard diet and water *ad libitum*. The animals were maintained according to the guidelines recommended by Animal Welfare Board and approved by our institutional ethics committee. All procedures complied with the Declaration of Helsinki, as revised in 1996.

#### Acute toxicity studies

Swiss albino mice were used for acute toxicity study for MGEE. The standard conditions were maintained during the experiment with animals fasted overnight prior to the experiment. MGEE was fed orally with increasing dose upto a dose of 3000 mg/kg body wt.

#### CCl<sub>4</sub> induced hepatotoxicity and assessment of liver damage

The animals were divided into 4 groups of 6 animals each. Group I was given saline (5 ml/kg body wt/day, p.o.) serving as the normal control set. The positive control set designated as Group II received CCl<sub>4</sub> in paraffin oil (1:1, 2.5 ml/kg body wt/day, p.o.) once daily for seven consecutive days. Standard drug Silymarin (100 mg/kg body wt, p.o.) was given to animals of Group III once daily for 7 days and simultaneously administered with CCl4 with equal volume of paraffin oil. Group IV received MGEE (150 mg/kg body wt, p.o) once daily for seven consecutive days, simultaneously with equal mixture of CCl<sub>4</sub> and paraffin oil. After 24 h of last treatment of CCl4, animals were sacrificed. Blood was collected and serum was separated from clotted blood by centrifugation at 2500 rpm for 15 min and biochemical investigations were performed. The liver of the animals of all sets were excised and their antioxidant status were determined. For histopathological assessment of liver damage, liver tissue was cut and fixed in 10% buffered formalin.

#### **Biochemical determinations**

Serum hepatic marker enzymes namely, serum glutamate pyruvate transaminase  $(SGPT)^{26}$ , serum glutamate oxaloacetate transaminase  $(SGOT)^{26}$ , total and direct bilirubin<sup>27</sup> and alkaline phosphatase  $(ALP)^{28}$  were measured using assay kits (Span Diagnostic, Surat). The extent of hepatocyte necrosis was determined with these activities as markers.

#### **Evaluation of antioxidant status**

Dissected out liver samples were washed immediately with ice-cold saline to remove excess blood on it. Liver tissue was homogenized in cold PBS (50 mM, pH 7) at a concentration of 10% (w/v). The homogenate was then centrifuged at  $5000 \times \text{g}$  for 10 minutes at 4°C to obtain the supernatant, which was used for the assay of superoxide dismutase (SOD)<sup>29</sup>, catalase (CAT)<sup>30</sup>, malondialdehyde (MDA)<sup>31</sup> and estimation of GSH<sup>32</sup>. Determination of protein was done by the method of Lowry et al.<sup>33</sup>.

#### Histopathological examination

Fresh Liver tissue that was fixed in 10% formalin, was dehydrated in ethanol gradient (30-100%), cleared in xylene and infiltrated with wax at 57°C. The tissues thus cleared were embedded in paraffin.  $4\mu$ m thick were prepared from each liver and stained by hematoxylin-eosin (H&E). Assessment of necrosis, fatty infiltration,

fibrosis, lymphocyte infiltration and so forth were done by examining the sections under bright field microscope.

#### Statistical analysis

All data are represented as mean  $\pm$  SD. One-way analysis of variance (ANOVA) followed by Duncan multiple range test was done to determine significant differences in all parameters. Values were considered statistically significant at P values <0.05 compared to the CCl<sub>4</sub> group.

## RESULTS

#### **Phytochemical analysis**

MGEE was found to have high concentration of phenolic compounds and flavonoids as 400 mg PE/100 g dry weight and 158 mg QE/100 g dry weight respectively.

## Acute toxicity studies

MGEE when administered upto 3000 mg/ kg body wt dose does not exhibit signs and symptoms of toxicity and mortality.

#### Effects of extract on serum enzyme parameters

The hepatoprotective effects of MGEE on CCl<sub>4</sub> induced hepatic injury in mice are shown on Table 1. The CCl<sub>4</sub> receiving group (II) as expected, revealed significantly higher increase in liver function indices such as SGPT, SGOT and ALP (P<0.05) compared to the normal group. The increased activity of serum enzymes may explain cell membrane break down and death<sup>34</sup>. CCl<sub>4</sub> intoxication even produced a significant (P<0.05) rise in serum bilirubin thereby indicating hepatic damage<sup>35</sup>. Treatment with ethanolic extract in group (IV) significantly (P<0.05) lowered the activities of serum marker enzymes, bilirubin, comparable to standard drug silymarin and towards normalization. Serum transaminases (SGPT and SGOT) were inhibited by 55.02% and 62.59% respectively compared with the control group animals whereas the extract showed inhibition of 39.26% in ALP level with respect to the control set.

#### Effects of extract on MDA, GSH, SOD, CAT levels

A marked increase in the levels of MDA was found in the livers of animals in CCl<sub>4</sub> intoxicated group (II) when compared to the normal set (Table II). Treatment with the extract in Group IV mice resulted in significant (P<0.05) lowering of MDA when compared with positive control set. A significant decrease in SOD, CAT, GSH status were observed on CCl<sub>4</sub> intoxication, whereas treatment with the extract appeared to exert a beneficial effect since the hepatic antioxidant level is restored to a extent comparable to normal and drug control groups. In the CCl<sub>4</sub> intoxicated group (II), GSH, SOD and CAT were depleted to 0.247  $\mu$ g/mg, 4.69 U/mg and 56.7 U/mg respectively. The reduced levels were ameliorated to values as 0.324  $\mu$ g/mg (P<0.05), 6.41 U/mg (P<0.05) and 59.9 U/mg (P>0.05) in the extract treated groups.

Table 1: Effect of MGEE on biochemical	parameters of serum in mice
--	-----------------------------

Group	Treatment	SGPT (IU/ l)	SGOT (IU/ l)	ALP (KA)	TB (mg/dl)	DB (mg/dl)
Group I	Normal	68.5 ± 15 <sup>a</sup>	98 ± 26 <sup>a</sup>	$7.82 \pm 0.28^{a}$	1.219 ± 0.43 <sup>a</sup>	$0.131 \pm 0.031^{a}$
Group II	CCl <sub>4</sub>	235.67 ± 35 <sup>b</sup>	$270 \pm 40^{b}$	$13.13 \pm 0.94^{b}$	2.114 ± 0.38 <sup>b</sup>	$0.635 \pm 0.088^{b}$
Group III	Silymarin + CCl <sub>4</sub>	$78 \pm 12^{a}$	$96.4 \pm 14^{a}$	7.695 ± 0.65 <sup>a</sup>	$1.296 \pm 0.26^{a}$	$0.139 \pm 0.045^{a}$
Group IV	Ethanolic extract + CCl <sub>4</sub>	$106 \pm 24^{a}$	$101 \pm 26^{a}$	$7.975 \pm 0.48^{a}$	$1.43 \pm 0.22^{a}$	$0.219 \pm 0.034^{a}$

Values carrying different superscript for each parameter are significantly different (P<0.05). SGPT, serum glutamate pyruvate tranaminase; SGOT, serum glutamate oxaloacetate transaminase; ALP, alkaline phosphatase; TB, total bilirubin; DB, direct bilirubin; KA, King-Armstrong Unit.

Group	Treatment	MDA	GSH	SOD	CAT (U/mg)
P		(nmol/mg)	$(\mu g/mg)$	(U/mg)	
Group I	Normal	$185.4 \pm 1.1^{a}$	0.495 ± 0.051ª	$7.42 \pm 0.42^{a}$	$80.7 \pm 6.4^{a}$
Group II	CCl <sub>4</sub>	477.3 ± 5.6 <sup>b</sup>	$0.247 \pm 0.044^{b}$	4.69 ± 0.19 <sup>b</sup>	56.7 ± 4.5 <sup>b</sup>
Group III	Silymarin + CCl <sub>4</sub>	253.4 ± 3.6°	0.399 ± 0.048°	6.98 ± 0.42°	69.4 ± 2.3°
Group IV	Ethanolic extract + CCl <sub>4</sub>	$289.5 \pm 5.4^{d}$	$0.324 \pm 0.032^{\circ}$	6.41 ± 0.43 <sup>c</sup>	$59.9 \pm 1.4^{b}$

Table 2: Effect of MGEE on liver MDA, SOD, CAT and GSH

Values carrying different superscript for each parameter are significantly different (P<0.05). MDA, malondialdehyde; GSH, reduced glutathione; SOD, superoxide dismutase; CAT, catalase

#### Histopathological examinations

Histopathological observations showed extensive damage characterized by severe necrosis, damaged cell membrane, degenerated nuclei, fibrosis, broad infiltration of lymphocytes in the

hepatocyte of CCl<sub>4</sub> exposed animals (Figure 1). In group IV mice (exposed to CCl<sub>4</sub> and ethanolic extract), the histoarchitecture of liver sections showed minimal disruption. More or less normalized lobular pattern was observed with prominent cytoplasm and visible central veins.

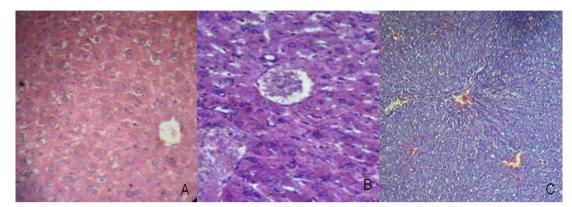

Fig. 1: (A) Liver section of normal control mice: normal hepatic cells with well preserved cytoplasm, well brought out central vein and prominent nucleus. (B) Liver section of CCl<sub>4</sub> treated mice showing necrotic lesions, fatty infiltration, fibrosis, infiltration of lymphocytes and loss of cellular boundaries. (C) Liver section of mice treated with CCl<sub>4</sub> and extract showing well brought out central vein, hepatic cell with well preserved cytoplasm and prominent nucleus.

## DISCUSSION

Hepatic damage by CCl<sub>4</sub> exposure is the most common model for hepatoprotective drug development<sup>36</sup>. CCl<sub>4</sub> induces hepatotoxicity by metabolic activation; therefore, it selectively causes toxicity in liver cells maintaining semi-normal metabolic function<sup>37</sup>. In the present study, MGEE when administered orally exhibited hepatoprotective actions. The evidence of hepatic damage was noted by the level of increased serum enzymes (SGPT, SGOT and ALP), serum bilirubin content  $^{\scriptscriptstyle 38}$  and by histopathological studies. The experimental damage produced by CCl4 intoxication resembles viral hepatitis histologically<sup>39</sup>. Treatment with the extract lowers serum transaminases and alkaline phosphatase indicating stabilization of plasma membrane as well as repair of hepatic injury. Reduction of serum transaminases near normal levels suggested regeneration of hepatocytes with healing of hepatic parenchyma<sup>40</sup>. Even pathological alteration in biliary flow is reflected by the enzyme ALP<sup>41</sup>. Marked increase in serum bilirubin content is also in relation with CCl4 induced elevation of serum enzymatic activity. Depletion of raised bilirubin with concurrent suppression of increased ALP as may be induced by the ethanolic extract suggests the ability of the extract to stabilize biliary dysfunction during CCl<sub>4</sub> induced liver injury in mice. The histopathological studies was performed to provide direct evidence of the possibility of the extract being able to minimize disruption of structure of hepatocytes and accelerates hepatic regeneration thus decreasing the leakage of SGPT, SGOT and ALP into the circulation.

Our study also coincides with earlier works that demonstrated hepatoprotective potential of various extracts and purified compounds of several mushrooms. CCl<sub>4</sub> induced chronic hepatotoxicity in rats is protected by ethyl acetate extract of *Phellinus rimosus*<sup>1</sup>. *In vitro* and *in vivo* protective effects of *Ganoderma lucidum* proteoglycan were exhibited on CCl<sub>4</sub> induced hepatic tissue damage<sup>23</sup>. *Lentinus edodes, Grifola frondosa, Tricholoma lobayense, Ramaria botrytis, Calocybe indica* and *Astraeus hygrometricus* are also reported to have significant hepaprotective activites<sup>15, 17, 42, 43</sup>.

The antioxidant and hepatoprotective activities of the extract may be due to the presence of flavonoid and phenolic compounds, which has been shown by the preliminary phytochemical analysis of the extract<sup>44</sup>. Our earlier works show strong *in vitro* free radical scavenging activity and inhibition of lipid peroxidation by MGEE<sup>22</sup>. Here, an investigation has been made to find out the correlation between antioxidant status of the liver and hepatoprotective

activity. In the CCl<sub>4</sub> alone treated animals, alterations were evident in the antioxidant status of the hepatocytes. The treatment of MGEE effectively protected the decline of antioxidant activity. Estimation of hepatic constituents, MDA, GSH, SOD and CAT levels were done to assess the *in vivo* antioxidant status. SOD and catalase are important enzymes, which project against the free radical injury mediated. Low levels of the antioxidant enzymes SOD and CAT in CCl4 treated animals might be due to the overwhelming effects of free radicals, as evidenced by the elevated levels of lipid peroxidation<sup>45</sup>. One of the major mechanisms to inhibit the process of lipid peroxidation is scavenging of free radicals derivatives. Significant decrease in MDA level in MGEE treated group reveals diminished lipid peroxidation. Simultaneously, significant increase in GSH, SOD and CAT content of liver suggested antioxidant activity of MGEE. Thus, it can be concluded that MGEE is able to confer protection against hepatotoxicity induced by CCl4 in mice model. The possible mechanism may be due to its antioxidant property and ability to scavenge free radicals, which can be correlated to the presence of flavonoid and phenolic compounds in MGEE.

## REFERENCES

- Ajith TA, Sheena N, Janardhanan KK. *Phellinus rimosus* protects carbon tetrachloride-induced chronic hepatotoxity in rats: antioxidant defense mechanism. Pharm Biol 2006; 44: 467–74.
- Borzelleca JF, O' Hara TM, Gennings C, Granger RH, Sheppard MA, Condie Jr LW. Interactions of water contaminants. I. Plasma enzyme activity and response surface methodology following gavage administration of CCl<sub>4</sub> and CHCl<sub>3</sub> or TCE singly and in combination in the rat. Fundam Appl Toxicol 1990; 14: 477–90.
- Brattin WJ, Glende EA, Recknagel RO. Pathological mechanism in carbon tetrachloride hepatotoxicity. J Free Radic Biol Med 1985; 1: 27–38.
- Abdel-Rahman MK, Abd El-Megeid AA. Hepatoprotective effect of soapworts (*Saponaria officinalis*), pomegranate peel (*Punica granatum* L) and cloves (*Syzygium aromaticum linn*) on mice with CCl<sub>4</sub> hepatic intoxication. World J Chem 2006; 1: 41–6.
- Augusti KT, Anuradha, Prabha SP, Smitha KB, Sudheesh M, George A, et al. Nutraceutical effects of oil, its nonpolar fraction and a *Ficus* flavanoid as compared to vitamin E in CCl<sub>4</sub> induced liver damage in rats. Indian J Exp Biol 2005; 43: 437–44.
- Muriel P. Peroxidation of lipids and liver injury. In: Baskin SI, Salem H, editors. Antioxidants, oxidants and free radicals. Washington: Taylor and Francis Publications; 1987. p. 237–57.

- Sultana S, Ahmad S, Khan N, Jahangir T. Effect of *Emblica* officinalis (Gaertn) on CCl<sub>4</sub> induced hepatic toxicity and DNA synthesis in Wistar rats. Indian J Exp Biol 2005; 43: 430–6.
- 8. Edwards MJ, Keller BJ, Kauffman FC, Thurman RG. The involvement of kupffer cells in carbon tetrachloride toxicity. Toxicol Appl Pharmacol 1995; 119: 275–9.
- Chattopadhyay RR. Possible mechanism of hepatoprotective activity of *Azadirachta indica* leaf extract. Part II. J Ethnopharmacol 2003; 89: 217–9.
- 10. Chatterjee TK. Medicinal Plants with Hepatoprotective Properties in Herbal Opinions. vol. III. Calcutta: Books and Allied (P) Ltd; 2000. p. 135.
- Lindequist U, Niedermeyer THJ, Julich WD. The pharmacological potential of mushrooms. *eCAM* 2005; 2: 285– 99.
- Acharya K. Medicinal properties of mushroom. In: Acharya SN, Thomas JE, editors. Advances in Medicinal Plant Research. Kerala (India): Research Signpost; p. 215–36.
- Biswas G, Sarkar S, Acharya K. Free radical scavenging and anti-inflammatory activities of the extracts of *Astraeus hygrometricus* (Pers.) Morg. Lat Am J Pharm 2010; 29: 549–53.
- 14. Biswas G, Rana S, Sarkar S, Acharya K. Cardioprotective activity of ethanolic extract of *Astraeus hygrometricus* (Pers.) Morg. Pharmacologyonline 2011; 2: 808–17.
- 15. Biswas G, Sarkar S, Acharya K. Hepatoprotective activity of the ethanolic extract of *Astraeus hygrometricus* (Pers.) Morg. Dig J Nanomater Bios 2011; 6: 637–41.
- 16. Chatterjee S, Biswas G, Basu SK, Acharya K. Antineoplastic effect of mushrooms: a review. Aust J Crop Sci 2011; 5: 904–11.
- 17. Chatterjee S, Dey A, Dutta R, Dey S, Acharya K. Hepatoprotective Effect of the Ethanolic Extract of *Calocybe indica* on Mice with CCl<sub>4</sub> Hepatic Intoxication. Int J PharmTech Res 2011; 3: 2162–8.
- Pradeep K, Mohan CVR, Anand KG, Karthikeyan S. Effect of pretreatment of *Cassia fistula* Linn. leaf extract against subacute CCl<sub>4</sub> induced hepatotoxicity in rats. Indian J Exp Biol 2005; 43: 526–30.
- 19. Acharya K, Yonzone P, Rai M, Acharya R. Antioxidant and nitric oxide synthase activation properties of *Ganoderma applanatum*. Indian J Exp Biol 2005; 43: 926-9.
- Pal J, Ganguly S, Tahsin KS, Acharya K. In vitro free radical scavenging activity of wild edible mushroom, *Pleurotus* squarrosulus (Mont.) Singer. Indian J Exp Biol 2010; 47: 1210– 18.
- Acharya K, Chatterjee S, Ghosh S. Comparative evaluation on the free radical scavenging activity of eleven Indian cultivated strains of *Pleurotus ostreatus*. Pharmacologyonline 2011; 1: 440–50.
- Banerjee A, Biswas G, Rai M, Saha GK, Acharya K. Antioxidant and nitric oxide synthase activation properties of *Macrocybe gigantea* (Massee) Pegler & Lodge. Global J Biotechnol Biochem 2007; 2: 40–4.
- Yang XJ, Liu J, Ye LB, Yang F, Ye L, Gao JR, Wu ZH. *In vitro* and *in vivo* protective effects of proteoglycan isolated from mycelia of *Ganoderma lucidum* on carbon tetrachloride- induced liver injury. World J Gastroenterol 2006; 12: 1379–85.
- 24. Slinkard K, Singleton VL. Total phenol analyses: automation and comparison with manual methods. Am J Enol Vitic 1977; 28: 49–55.

- Park YK, Koo MH, Ikegaki M, Contado JL. Comparison of the flavonoid aglycone contents of Apis mellifera propolis from various regions of Brazil. Arq Biol Tecnol 1977; 40: 97–106.
- 26. Reitman S, Frankel AS. A colorimetric method for the determination of serum glutamic oxaloacetic and glutamic pyruvic transaminases. Am J Clin Pathol 1957; 28: 56–63.
- 27. Jendrassik L, Grof P. Vereinfachte photometrische Methode zur Beshmung des Bilirubins. Biochem Z 1938; 297: 81–9.
- Kind PRN, King EJ. Estimation of plasma phosphatase by determination of hydrolyzed phenol with antipyrene. J Clin Pathol 1954; 7: 322–6.
- Mc Cord JM, Fridovich I. Superoxide dismutase, an enzymatic function for erythrocuprein. J Biol Chem 1969; 244: 6049–55.
- Beers RF, Sizer IW. A spectrophotometric method for measuring the breakdown of hydrogen peroxide by catalase. J Biol Chem 1952; 195: 133–40.
- 31. Yagi K, Rastogi R. Assay for lipid peroxides in animal tissues by thiobarbituric acid reaction. Anal Biochem 1979; 95: 351–8.
- Ellmann GL. Tissue sulfhdyrl group. Arch Biochem Biophy 1959; 82: 70–2.
- Lowry HD, Rosenberg NJ, Farr AL, Randa RJ. Protein measurement with Folin phenol reagent. J Biol Chem 1951; 193: 265–75.
- Kaplowitz N, Aw TY, Simon FR, Stolz A. Drug-induced hepatotoxicity. Ann Intern Med 1986; 104: 826–39.
- Plaa GL, Hewitt WR. Detection and evaluation of chemical induced liver injury. In: Hayes AW, editor. Principles and Methods of Toxicology. New York: Raven Press; 1982. p. 407–40.
- Plaa GL, Hewitt WR. Quantative evaluation of indices of hepatotoxicity. In: Hayes AW, editor. Toxicology of the Liver. New York: Raven Press; 1982. p. 103–20.
- Firdous SM, Sravanthi K, Debnath R, Neeraja K. Protective effect of ethanolic extract and its ethylacetate and n-butanol fractions of *Sechium edule* fruits against carbon tetrachloride induced hepatic injury in rats. Int J Pharm Pharm Sci 2012; 4(1): 354–9.
- Sallie R, Tredger JM, William R. Drugs and the liver. Biopharm Drug Dispos 1991; 12: 251–9.
- James GWL, Pickering RW. The protective effect of a novel compound RU- 18492 on galactosamine induced hepatoxicity in rats. Drug Res 1976; 26: 2197–9.
- 40. Thawbrew MI, Joice PDTM, Rajatissa WA. Comparative study of efficacy of *Paetta indica* and *Osbeckia octandra* in the treatment of liver dysfunction. Planta Med 1987; 53: 239–41.
- Plaa GL, Hewitt WR. In: Hayes AW, editor. Principle and Methodology of Toxicology. vol. II. New York: Raven Press; 1989. p. 399.
- Ooi VEC. Hepatoprotective effect of some edible mushrooms. Phytother Res 1996; 10: 536–8.
- Kim HJ, Lee KR. Effect of *Ramaria botrytis* methanol extract on antioxidant enzyme activities in benzo(a)pyrene-treated mice. Korean J Food Sci Technol 2003; 354: 286–90.
- 44. Di Carlo G, Mascola N, Izzo AA, Capasso F. Flavonoids: old and new aspects of a class of natural therapeutic drugs. Life Sci 1999; 65: 337–53.
- 45. Sharma V, Verma RB, Sharma S. Preliminary evaluation of the hepatic protection by pharmacological properties of the aqueous extract of *Asparagus racemosus* in lead loaded swiss albino mice. Int J Pharm Pharm Sci 2012; 4(1): 55–62.