ASIAN JOURNAL OF PHARMACEUTICAL AND CLINICAL RESEARCH



# HEPATOPROTECTIVE ACTIVITY OF AQUEOUS EXTRACT OF OXALIS DEBILIS KUNTH AGAINST CCL<sub>4</sub> - INDUCED LIVER DAMAGE

# **ROJINI ATHOKPAM, MEENAKSHI BAWARI\*, MANABENDRA DUTTA CHOUDHURY**

Department of Life Science and Bioinformatics, Assam University, Silchar-788011, Assam, India. Email: rojiniath@gmail.com

Received: 12 April 2017, Revised and Accepted: 29 May 2017

# ABSTRACT

**Objective:** To evaluate the hepatoprotective activity of aqueous extract of *Oxalis debilis* Kunth in carbon tetrachloride (CCl<sub>4</sub>)-induced hepatotoxicity in Swiss albino mice.

**Methods:** Hepatotoxicity was induced by CCl<sub>4</sub> 30% in olive oil (1 ml/kg intraperitoneally). Mice were treated with aqueous extract of *O. debilis* at doses of 250 and 500 mg/kg body weight orally for 14 days. There were two groups, pre-treatment (once daily for 14 days before CCl<sub>4</sub> intoxication) and post-treatment (2, 6, 24, and 48 hrs after CCl<sub>4</sub> intoxication). The observed effects were compared with a known hepatoprotective agent, silymarin.

**Results:** Pre-treatment and post-treatment groups of aqueous extract of *O. debilis* significantly reduced elevated serum levels of serum transaminases, alkaline phosphatase, and bilirubin and increased the level of total protein as compared to CCl<sub>4</sub>-treated group. The histopathological study also confirms the hepatoprotection. Preliminary qualitative phytochemical analysis of the plant revealed the presence of phenolic compounds, tannins, flavonoids, and saponins.

**Conclusion:** The results of this study suggest that *O. debilis* can be used as safe, cheap, and alternative preventive and protective drugs against liver injury. The protective effect observed could be attributed to the presence of various phytochemicals which are responsible for the restoration of liver damage.

Keywords: Oxalis debilis, Hepatoprotective, Carbon tetrachloride, Liver, Transaminases.

© 2017 The Authors. Published by Innovare Academic Sciences Pvt Ltd. This is an open access article under the CC BY license (http://creativecommons. org/licenses/by/4. 0/) DOI: http://dx.doi.org/10.22159/ajpcr.2017.v10i9.19100

# INTRODUCTION

Plants are the chief source of many useful compounds and possess the broadest spectrum of synthetic activities. In traditional practice, the therapeutic value of medicinal plants has been exploited for the management of various disease conditions. And as a result, a growing interest has emerged around the globe in rediscovering medicinal plants as useful therapeutic agents. Synthetic drugs available in the market come with severe side effects which led to focus in demand of ethnopharmacological drug discovery [1]. Herbal medicine has gained more attention and popularity because of their safety and efficacy and it is considered to be of great importance among different rural or indigenous communities in developing countries [2].

The liver is an important and primary target organ for nearly all toxic chemicals because of its unique metabolism and relationship to the gastrointestinal tract [3]. Worldwide, liver disorders have become serious health problem and a cause of morbidity and mortality due to its limited prevention and treatment options. Liver injury is initiated by the various toxic agents produced by chemicals, alcohol, and viruses [4]. The most common liver diseases are jaundice, hepatitis, cirrhosis, and fatty liver.

*Oxalis debilis* is tristylous species and it is a member of bulb-forming section Ionoxalis, it is an aggressive weed easily propagated from bubils [5]. Leaves along with petiole of this plant are eaten as a vegetable and it is also used as a souring agent in curry. Medicinally, it is useful for treating appetite loss and antidote to toxicity [6-9].

Carbon tetrachloride (CCl<sub>4</sub>) is a well-known and most widely used hepatotoxin to induced liver injury in a large range of laboratory animals. Fatty liver, cirrhosis, and necrosis are the most remarkable pathological characteristics in  $CCl_4$ -induced hepatotoxicity and shown

to be superficially similar to the human cirrhosis of the liver [10]. In the present study, we aimed to determine the hepatoprotective activity of aqueous extract of *O. debilis* Kunth in  $CCl_4$ -induced hepatotoxicity.

## **METHODS**

## Plant collection and authentication

The whole plant of *O. debilis* was collected from vegetable growing area of Imphal district, Manipur, India. The material was identified and authenticated in Botanical survey of India (BSI), Eastern Regional Centre, Shillong, India. A voucher specimen was deposited in the Department of Life Science and Bioinformatics, Assam University, Silchar, India.

## **Preparation of extract**

The plant parts were shade dried, powdered with a mechanical grinder and passed through a sieve and were extracted with distilled water in the ratio of 1:10 w/v (weight/volume). The extract thus obtained was concentrated and dried in a vacuum desiccator. The aqueous extract of *O. debilis* was prepared fresh each time after triturating with distilled water immediately before the administration.

# Preliminary phytochemical screening

The crude aqueous extract was subjected to preliminary phytochemical qualitative analysis to test for the presence of various chemical constituents such as alkaloids, carbohydrates, glycosides, saponins, proteins, amino acids, phytosterols, fixed oils, fats, phenolic compounds, and flavonoids [11-18].

#### **Experimental animals**

The Swiss albino male mice, 8-12 weeks old (weighing between 22 and 28 g) were procured from Pasteur Institute, Shillong, Meghalaya. The animals were housed in large, clean polypropylene cages in a

temperature-controlled room (27±3°C) with 12 hrs light and dark cycle, free access to water ad libitum and fed with standard pellet diet. All the experiments and protocols described in the present study were approved by the Institutional Ethical Committee (IEC) of Assam University, Silchar, (Reg. No. IEC/AUS/2013-045 dt-20/3/13).

#### Dose selection

The dosage of the extract was determined after toxicity test  $(LD_{50})$  median lethal dose described by Lorke [19]. The 250 mg/kg b.wt and 500 mg/kg b.wt were taken as the low and medium doses.

## **Experimental design**

The experiment was designed following the method of Vuda *et al.* [20] The mice were divided into eight groups of six mice each group. Group I served as a normal control for both pre-treatment and post-treatment and received distilled water orally for 14 days. Group II served as a toxic control and received distilled water orally for 14 days and on the 14<sup>th</sup> day, they received 30% CCl<sub>4</sub> in olive oil (1 ml/kg b. wt, i.p.). Groups III and IV served as pre-treatment groups. They received an aqueous extract of *O. debils* orally at a dose of 250 and 500 mg/kg b. wt. for 14 days, respectively, and on the 14<sup>th</sup> day, they received 30% CCl<sub>4</sub> in olive oil (1 ml/kg b. wt, i.p.), 2 h after administration of the past dose of the plant extract.

Group V served as the standard for the pre-treatment group and they received standard drug silymarin 100 mg/kg b. wt. orally for 14 days and on the 14<sup>th</sup> day they received 30% CCl<sub>4</sub> in olive oil (1 ml/kg b. wt, i.p.), 2 hrs after administration of the past dose of silymarin. Group VI and VII served as post-treatment groups. They received distilled water orally for 14 days and on the 14<sup>th</sup> day received 30% CCl<sub>4</sub> in olive oil (1 ml/kg b. wt, i.p.) followed by the aqueous extract of *O. debilis* orally at a dose of 250 and 500 mg/kg b. wt., respectively, at 2, 6, 24, and 48 hrs after CCl<sub>4</sub> intoxication. Group VIII served as the standard for the post-treatment group and received distilled water orally for 14 days and on the 14<sup>th</sup> day received 30% CCl<sub>4</sub> in olive oil (1 ml/kg b. wt, i.p. followed by silymarin 100 mg/kg b. wt. orally at 2, 6, 24, and 48 hrs after CCl<sub>4</sub> intoxication.

All the mice were sacrificed 50 hrs after  $CCl_4$  intoxication and blood were collected and allowed to clot for 45 minutes at room temperature. Serum was separated by centrifugation at 2500 rpm for 15 minutes and used for biochemical estimations.

# Measurement of serum biochemical parameters

The activities of serum aspartate transaminase, alanine transaminase, alkaline phosphatase (ALP), total bilirubin (TB), direct bilirubin (DB), and total protein (TP) were estimated using standard methods [21-24].

# Histopathology

The liver was collected and fixed in 10% formalin, cleared in xylene, and embedded in paraffin. Section of 4-5  $\mu$ m thickness was prepared and stained with hematoxylin and eosin (H-E) dye and observed under a microscope to examined histopathological changes in the liver.

## Statistical analysis

The data are expressed as  $\pm$  SEM one-way analysis of variance followed by multiple comparisons with the Tukey *post hoc* test to compare different parameters between the groups. Statistical analysis was performed using the SPSS statistical software package, version 21.0 for windows. The results were considered to be statistically significant at p<0.05.

# **RESULTS AND DISCUSSION**

The qualitative phytochemical analysis of an aqueous extract of *O. debilis* showed the presence of carbohydrates, flavonoids, saponins, phenolic compounds, and tannins (Table 1). CCl<sub>4</sub>-induced animals group showed a significant increase in the levels of serum glutamic oxaloacetic transaminase (SGOT), serum glutamate-pyruvate transaminase (SGPT), ALP, TB, and DB (p<0.001) as compared to normal (Figs. 1-5). The

Table 1: Phytochemical screening of aqueous extract of Oxalis debilis

Components	Aqueous extract
Alkaloid	-
Carbohydrate	-
Glycoside	-
Protein	-
Amino acids	-
Phytosterol	-
Fixed oil and fats	-
Phenolic compound	+
Tannin	+
Flavonoid	+
Saponin	+

-: Absence, +: Presence, O. debilis: Oxalis debilis

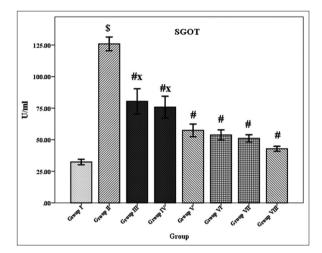

Fig. 1: Effects of aqueous extract of *Oxalis debilis* on serum glutamic oxaloacetic transaminase in experimental animals. Values are expressed as mean ± S.E.M (n=6). <sup>s</sup>p<0.001 when compared to Group I, <sup>#</sup>p<0.001 when compared to Group II, <sup>x</sup>p<0.01 when compared to Group VIII

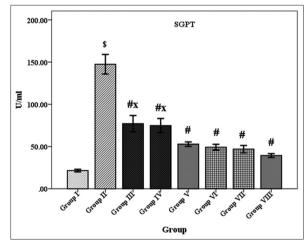

Fig. 2: Effects of aqueous extract of *Oxalis debilis* on serum glutamic pyruvic transaminase in experimental animals. Values are expressed as mean ± S.E.M (n=6). <sup>s</sup>p<0.001 when compared to Group I, <sup>#</sup>p<0.001 when compared to Group II, <sup>x</sup>p<0.01 when compared to Group VIII

animal treated with the standard drug silymarin reduces the serum levels of all above-mentioned parameters significantly when compared to  $CCl_4$  (p<0.001). The pre-treatment and the post-treatment groups at

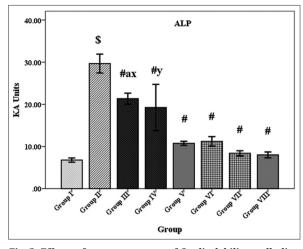

Fig. 3: Effects of aqueous extract of *Oxalis debilis* on alkaline phosphatase in experimental animals. Values are expressed as mean ± S.E.M (n=6). <sup>s</sup>p<0.001 when compared to Group I, <sup>#</sup>p<0.001 when compared to Group II, <sup>a</sup>p<0.05 when compared to Group V, <sup>x</sup>p<0.01 and <sup>y</sup>p<0.05 when compared to Group VIII

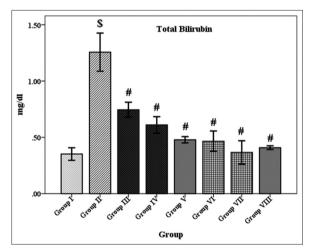

Fig. 4: Effects of aqueous extract of *Oxalis debilis* on serum total bilirubin in experimental animals. Values are expressed as mean  $\pm$  S.E.M (n=6). <sup>s</sup>p<0.001 when compared to Group I, <sup>#</sup>p<0.001 when compared to Group II

the doses 250mg/kg and 500mg/kg of O. debilis showed a significant decrease in the serum levels (p<0.05, p<0.01, p<0.001) when compared to the animals treated with CCl<sub>4</sub>. However, when these groups were compared with those of silvmarin-treated animal groups, the pretreatment group of both doses 250 mg/kg and 500mg/kg showed a significant difference at SGOT, SGPT (p<0.01), and ALP levels (p<0.01, p<0.05), respectively. There were no such significant differences of all the animals groups treated with O. debilis at the serum levels of total and direct bilirubin when compared with the silymarin-treated groups. The serum protein level of the animal groups except the CCl<sub>4</sub>-treated group measured toward normalization (Fig. 6). Comparative analysis showed that the post-treatment groups found to be more effective than pre-treatment groups and both doses of the post-treatment groups showed no significance at the various serum levels when compared with the silymarin (standard)-treated groups. The results obtained were supported by the histological studies (Fig. 7). The normal control group showed cells with distinct hepatic cells and sinusoidal spaces (Fig. 7a). Liver sections of the animals treated with CCl<sub>4</sub> showed disarrangement and degeneration of hepatocytes with intense centrilobular necrosis and vacuolization (Fig. 7b). The animals treated with the aqueous extract of O. debilis at doses 250 and 500 mg/kg in both pre-treatment and post-

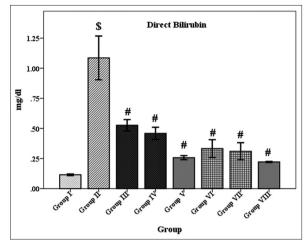

Fig. 5: Effects of aqueous extract of *Oxalis debilis* on serum direct bilirubin in experimental animals. Values are expressed as mean  $\pm$  S.E.M (n=6). <sup>s</sup>p<0.001 when compared to Group I, <sup>#</sup>p<0.001 when compared to Group II

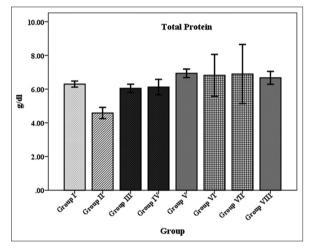

Fig. 6: Effects of aqueous extract of *Oxalis debilis* on serum protein in experimental animals

treatment groups showed portal vein congestion, less disarrangement, and degeneration of hepatocytes with less vacuolization and an absence of necrosis (Fig. 7c,d,f,g). The liver sections of the silymarintreated animal groups at a dose 100 mg/kg showed a cell damage protection (Fig. 7e and h). These histopathological studies confirmed the hepatoprotective effect of aqueous extract of *O. debils* against CCl<sub>4</sub>-induced hepatotoxicity.

In this experiment, it is found that post-treatment groups showed more hepatoprotective activity than pre-treatment groups for both doses. Protective efficacies of the post-treatment groups were found to be comparable to that of the silymarin-treated groups. CCl, is the most common and extensively used hepatotoxin in the experimental study of liver diseases. Administration of  ${\rm CCl}_{\!\scriptscriptstyle 4}$  causes acute liver damage that mimics the damage done to the liver due to natural causes. CCl<sub>4</sub> is biotransformed by cytochrome  $P_{450}$  to free radicals (trichloromethyl, Cl<sub>2</sub>C-CCl<sub>2</sub> (hexachloroethane), COCl<sub>2</sub> (phosgene) which are to known to involve in the pathogenesis of liver. This result in the necrosis of liver due to peroxidation of lipids, covalent binding of macromolecules, disruption of metabolic mechanisms in mitochondria, decrease in the levels of phospholipids, increase in triglycerides levels, inhibition of calcium pumps of microsomes [3]. Excessive generation of reactive oxygen species results in the damage of plasma membrane making it unable to resist leakage of cytosolic proteins into the bloodstream.

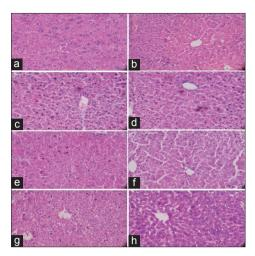

Fig. 7: Effects of *Oxalis debilis* on the liver histopathological photomicrographs of the experimental animal groups. (a) normal control group, (b) toxic control group (CCl<sub>4</sub>-treated group), (c and d) pre-treatment group (*O. debilis* 250 mg/kg + CCl<sub>4</sub> and *O. debilis* 500 mg/kg + CCl<sub>4</sub>), (e) standard for pre-treatment group (silymarin 100 mg/kg + CCl<sub>4</sub>), (f and g) post-treatment group (CCl<sub>4</sub> + *O. debilis* 250 mg/kg) and (h) standard for post-treatment group (CCl<sub>4</sub> + silymarin 100 mg/kg)

The extent of liver damage, in general, is assessed by histopathological evaluation and serum levels of SGOT, SGPT, ALP, TB, and TP release in circulation [25]. The elevated levels of these serum enzymes interpreted as a result of the liver cell destruction or changes in the membrane permeability indicated the severity of hepatocellular cell damage caused by  $CCl_4$  administration [26].

The enzymes SGOT and SGPT are important metabolic enzymes of the liver which normally exist in the cytoplasm but these enzymes enter into the circulatory system due to toxicity mediated altered permeability of the cellular membrane upon liver injury [27]. CCl<sub>4</sub>-induced elevation of ALP is in line with the high levels of serum bilirubin and the depletion of increased ALP with simultaneous suppression of raised bilirubin level indicates the stabilization of biliary dysfunction in the liver during the hepatic injury [4]. The higher concentration of bilirubin and lower concentration of TP confirms the depth and intensity of liver necrosis and the ability of the hepatoprotective drugs to reduce the injurious effects showed the index of its protectivity. Although serum enzymes levels are not a direct measure of hepatic injury, they showed the functional status of the liver. Hence, the lowering of enzyme level is a definite indication of hepatoprotection [28]. The treatment with the aqueous extract of O. debilis attenuated the increased in the levels of the serum enzymes suggesting that extract causes parenchymal cell regeneration in the liver, thus protecting membrane fragility and decreasing enzyme leakage [26]. The aqueous extract of O. debilis possesses various phytochemicals including flavonoids, saponins, tannins, and a polyphenolic compound which are natural antioxidants and can scavenge free radicals. Hence, the presence of these components may be attributed to the hepatoprotective activity in the plant [29].

# CONCLUSION

Our findings clearly revealed that the histopathological alterations produced by  $\text{CCl}_4$  in tissue were significantly reserved by the aqueous extract of *O. debilis* and silymarin correlating with its ability to reduce the activity of serum enzymes. In conclusion, the results of this study suggest that *O. debilis* can be used as safe, cheap, and alternative preventive and protective drugs against liver injury. The protective effect observed could be attributed to the presence of various phytochemicals which are responsible for the restoration of liver damage.

## ACKNOWLEDGMENT

We express our sincere thanks to Silchar Medical College and Hospital, Silchar for the help and advice in histopathological examination. We are also thankful to the Biotech Hub, Department of Life Science and Bioinformatics, Assam University, Silchar for the photomicrograph. A special acknowledgment is owed to the Director, Botanical Survey of India, Shillong for identification of the plant *O. debilis* Kunth.

# REFERENCES

- Mushtaq A, Masoodi MH, Wali AF, Ganai BA. Multiple treatment of *Eremurus himalaicus* extracts ameliorates carbon tetrachloride induced liver injury in rats. Int J Pharm Pharm Sci 2016;8(9):24-7.
- Sharma J, Gairola S, Gaur RD, Painuli RM. The treatment of jaundice with medicinal plants in indigenous communities of the Sub-Himalayan region of Uttarakhand, India. J Ethnopharmacol 2012;143(1):262-91.
- Anusha M, Venkateswarlu M, Prabhakaran V, Taj SS, Kumari BP, Ranganayakulu D. Hepatoprotective activity of aqueous extract of *Portulaca oleracea* in combination with lycopene in rats. Indian J Pharmacol 2011;43(5):563-7.
- Joshi BC, Prakash A, Kalia AN. Hepatoprotective potential of antioxidant potent fraction from *Urtica dioica* Linn. (whole plant) in CCl4 challenged rats. Toxicol Rep 2015;2:1101-10.
- Luo S, Zhang D, Renner SS. Oxalis debilis in China: Distribution of flower morphs, sterile pollen and polyploidy. Ann Bot 2006;98(2):459-64.
- Dutta U. Wild vegetables collected by the local communities from the chirang reserve forest of BTAD. Assam Int J Sci Adv Technol 2012;2(4):116-25.
- Adhikari B, Babu M, Saklani P, Rawat G. Medicinal plants diversity and their conservative status in wildlife institute of India (WII) campus, Dehradun. Ethnobot Leafl 2010;14:46-83.
- Begum SS, Gogoi R. Herbal recipe prepared during Bohag or Rongali Bihu in Assam. Indian J Tradit Knowl 2007;6:417-22.
- Saikia P, Khan ML. Diversity of medicinal plants and their uses in home gardens of upper Assam, Northeast India. Asian J Pharm Biol Res 2011;1(3):296-309.
- Yang CC, Fang JY, Hong TL, Wang TC, Zhou YE, Lin TC. Potential antioxidant properties and hepatoprotective effects of an aqueous extract formula derived from three Chinese medicinal herbs against CCl<sub>4</sub>induced liver injury in rats. Int Immunopharmacol 2013;15(1):106-13.
- Evans WC. Trease and Evans Pharmacognosy. 4<sup>th</sup> ed. Singapore: Harcourt Brace and Company, Asia Pvt Ltd.; 1997.
- Ramakhrishnan S, Rajan R. Textbook of Medical Biochemistry. 2<sup>nd</sup> ed. New Delhi, India: Orient Longman; 1994.
- Kokate CK. Practical Pharmacognosy. 4<sup>th</sup> ed. New Delhi, India: Vallabh Prakashan Publication; 1999.
- Fisher DB. Protein staining of ribboned epon sections for light microscopy. Histochemie 1968;16(1):92-6.
- Ruthman AC. Methods in Cell Research. Ithaca, New York: Cornell University Press; 1970.
- Gahan PB. Plant Histochemistry and Cytochemistry: An Introduction. U.S.A: Academic Press; 1984.
- Finar IL. Stereo Chemistry and the Chemistry of Natural Products. Vol. 2. Singapore: Longman; 1986.
- Mace ME. Histochemical localization of phenols in healthy and diseased banana roots. Physiol Plant 1963;16(4):915-25.
- Lorke D. A new approach to practical acute toxicity testing. Arch Toxicol 1983;54(4):275-87.
- Vuda M, D'Souza R, Upadhya S, Kumar V, Rao N, Kumar V, et al. Hepatoprotective and antioxidant activity of aqueous extract of *Hybanthus enneaspermus* against CCl<sub>4</sub>-induced liver injury in rats. Exp Toxicol Pathol 2012;64:855-9.
- Reitman S, Frankel S. A colorimetric method for the determination of serum glutamic oxalacetic and glutamic pyruvic transaminases. Am J Clin Pathol 1957;28(1):56-63.
- Kind PR, King EJ. Estimation of plasma phosphatase by determination of hydrolysed phenol with amino-antipyrine. J Clin Pathol 1954;7(4):322-6.
- Jendrassik L, Grof P. Simplified photometric methods to determine the blood bilirubin. Biochem Z 1938;297:81-9.
- Gornall AG, Bardawill CJ, David MM. Determination of serum proteins by means of the biuret reaction. J Biol Chem 1949;177(2):751-66.
- Rajalingam D, Varadharajan R, Palani S. Evaluation of hepatoprotective and antioxidant effect of *Combretum albidum* G. Don

against CCl<sub>4</sub> induced hepatotoxicity in rats. Int J Pharm Pharm Sci 2016;8(9):218-23.

- 26. Sharma S, Mehta BK. Comparative study of alcoholic and aqueous extracts of *Syzygium cumini* on carbon tetrachloride-induced hepatotoxicity in Wistar rats. Asian J Pharm Clin Res 2016;9:3-6.
- 27. Gao Q, Zhao X, Yin L, Zhang Y, Wang B, Wu X, et al. The essential oil of Artemisia capillaris protects against CCl<sub>4</sub> induced liver injury in vivo. Braz J Pharmacogn 2016;26(3):369-74.
- 28. Kumarappan C, Vijayakumar M, Thilagam E, Balamurugan M, Thiagarajan M, Senthil S, *et al.* Protective and curative effects of polyphenolic extracts from *Ichnocarpus frutescense* leaves on experimental hepatotoxicity by carbon tretrachloride and tamoxifen. Ann Hepatol 2011;10(1):63-72.
- Aneja S, Vats M, Aggarwal S, Sardana S. Phytochemistry and hepatoprotective activity of aqueous extract of *Amaranthus tricolor* Linn. Roots. J Ayurveda Integr Med 2013;4(4):211-5.